# Shark Anatomy

Label the shark anatomy using the word bank.

Lateral Line	Eyes	Pelvic Fins
Pectoral Fins	Teeth	Caudal Fin
Ventral Fin	Gills	Nares
Ampullae of Lorenzini		Dorsal Fins

# Shark Anatomy

## Answer Key



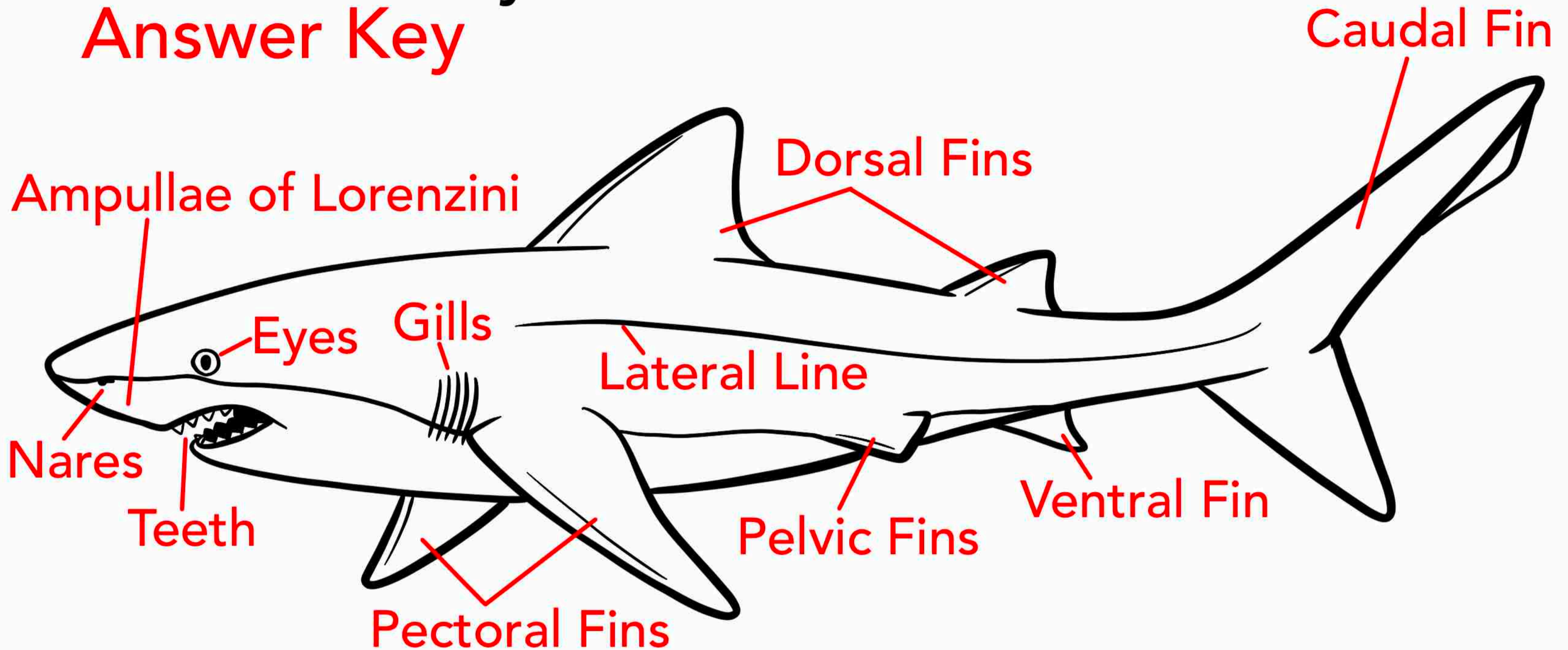

Label the shark anatomy using the word bank.

Lateral Line	Eyes	Pelvic Fins
Pectoral Fins	Teeth	Caudal Fin
Ventral Fin	Gills	Nares
Ampullae of Lorenzini		Dorsal Fins